



Neuroendocrine pituitary macroadenoma of a cat presenting with primary adipsia and hypernatraemia

Authors: Miller, Rachel L, Bell, Rory, Matiasek, Kaspar, Rosati, Marco, Housley, Daniel, et al.

Source: Journal of Feline Medicine and Surgery Open Reports, 1(1)

Published By: SAGE Publishing

URL: <https://doi.org/10.1177/2055116915589838>

BioOne Complete (complete.BioOne.org) is a full-text database of 200 subscribed and open-access titles in the biological, ecological, and environmental sciences published by nonprofit societies, associations, museums, institutions, and presses.

Your use of this PDF, the BioOne Complete website, and all posted and associated content indicates your acceptance of BioOne's Terms of Use, available at www.bioone.org/terms-of-use.

Usage of BioOne Complete content is strictly limited to personal, educational, and non - commercial use. Commercial inquiries or rights and permissions requests should be directed to the individual publisher as copyright holder.

BioOne sees sustainable scholarly publishing as an inherently collaborative enterprise connecting authors, nonprofit publishers, academic institutions, research libraries, and research funders in the common goal of maximizing access to critical research.



Neuroendocrine pituitary macroadenoma of a cat presenting with primary adipsia and hypernatraemia

Rachel L Miller¹, Rory Bell¹, Kaspar Matiasek², Marco Rosati², Daniel Housley¹ and Viktor Palus¹

Abstract

Case summary A male neutered Ragdoll cat aged 11 years and 9 months presented with a 6 month history of weight loss and a 1 month history of lethargy and adipsia. A thorough clinical investigation confirmed a diagnosis of primary adipsia and hypernatraemia secondary to a non-secretory neuroendocrine pituitary macroadenoma.

Relevance and novel information Primary adipsia is a very rare clinical entity. This report is the first to describe primary adipsia secondary to a non-secretory pituitary macroadenoma in the cat. The veterinary literature available in this field is very limited and this report adds a new differential diagnosis for cats presenting with primary hypodipsia.

Accepted: 5 May 2014

Introduction

Intracranial neoplasia is uncommon in cats, with a reported incidence of between 0.0035% and 2.2%.^{1,2} Pituitary tumours are the third most common feline brain tumour after meningioma and lymphoma, accounting for approximately 9% of all brain tumours.^{3,4} The most common neurological signs reported are blindness, altered consciousness or behavioural change.³ Non-specific clinical signs of lethargy, anorexia, weight loss and polyuria/polydipsia are also commonly reported. Concurrent endocrinopathies are frequently encountered, with diabetes mellitus identified in 50% of cases.³

This case report describes a cat with a non-secretory neuroendocrine pituitary macroadenoma presenting with adipsia and subsequent hypernatraemia. There are five reported cases of primary adipsia in cats;^{5–8} one case of thalamic and hypothalamic B-cell lymphoma with hypothalamic dysfunction and adipsia attributed to neoplasia;⁵ adipsia secondary to hydrocephalus in a 7-month-old cat;⁶ a case of cerebral trauma; and in the final two reported cases, a definitive diagnosis was not reached.^{7–9} Primary adipsia is equally rare in the dog, with only seven cases reported.^{8–14} To our knowledge, this is the first case report in cats describing a pituitary neuroendocrine tumour presenting with primary adipsia and hypernatraemia.

Case summary

A male neutered Ragdoll cat aged 11 years and 9 months was referred for evaluation of a 6 month history of weight loss and a 1 month history of lethargy and cessation of normal drinking.

A fortnight previously, the cat was examined at the referring veterinary practice. Investigations identified severe hypernatraemia (184 mmol/l [reference interval (RI) 138–155 mmol/l]), hyperchloraemia (139 mmol/l [RI 112–129 mmol/l]) and azotaemia (urea 13.1 mmol/l [RI 6–10 mmol/l], creatinine 173 µmol/l [RI 40–150 µmol/l]). The patient was hospitalised and received intravenous (IV) crystalloid fluid therapy. The cat's sodium concentrations normalised and the azotaemia reportedly resolved. No clinical abnormalities were reported at discharge.

¹Dick White Referrals, Six Mile Bottom, UK

²Section of Clinical and Comparative Neuropathology, Institute of Veterinary Pathology, Centre for Clinical Veterinary Medicine, Ludwig Maximilian University of Munich, Munich, Germany

Corresponding author:

Rachel Miller BVSc, Cert VA, DipECVIM-Ca, MRCVS, Dick White Referrals, Station Farm, London Road, Six Mile Bottom, Newmarket, CB8 0UH, UK
Email: rm@dwr.co.uk



Creative Commons CC-BY-NC: This article is distributed under the terms of the Creative Commons Attribution-NonCommercial 3.0 License (<http://www.creativecommons.org/licenses/by-nc/3.0/>) which permits non-commercial use, reproduction and distribution of the work without further permission provided the original work is attributed as specified on the SAGE and Open Access page (<http://www.uk.sagepub.com/aboutus/openaccess.htm>).

At presentation, the owner reported that they had not witnessed the cat drinking since the time of discharge from the referring vets. The cat was predominantly an indoor cat but occasionally went outside for short periods, during which time drinking activity was unknown. On examination, the patient was thin (body condition score 2/5) and demonstrated a depressed mental status. Based on clinical examination the patient was estimated to be 8% dehydrated. Abdominal palpation identified bilaterally small but normally shaped kidneys. Clinical and neurological examinations were otherwise within normal limits.

Serum biochemistry revealed a severe hypernatraemia (170 mmol/l [RI 138–155 mmol/l]) and borderline hyperchloraemia (130 mmol/l [RI 112–129 mmol/l]). A mild pre-renal azotaemia was identified: urea 12.7 mmol/l (RI 6–10 mmol/l), creatinine 174 μ mol/l (RI 40–150 μ mol/l) and urine specific gravity >1.050. Other haematological and serum biochemical abnormalities suggested haemoconcentration: total protein 79 g/l (RI 54–78 g/l), haematocrit 0.44 l/l (RI 0.29–0.46 l/l). The patient's serum osmolality was calculated using the formula ($2[\text{Na}^+] + \text{glucose} + \text{blood urea nitrogen}$), in accordance with recently published recommendations.¹⁵ This was elevated at 359 mOsm/kg (RI <330 mOsm/kg).

Treatment was initiated with IV 0.9% NaCl at 4.8 ml/kg/h, aiming to restore hydration over 24 h and providing ongoing maintenance requirements. Isotonic crystalloids were chosen with the aim of gradual sodium reduction of no more than 0.5 mEq/l/h to reduce the risk of cerebral oedema and increased intracranial pressure. The patient's electrolytes were monitored every 4–6 h, and a gradual reduction in sodium concentration was identified. After 24 h the patient's IV fluid rate was reduced to maintenance requirements and by 36 h serum sodium concentrations had reduced to 155 mmol/l (RI 138–155 mmol/l). The azotaemia resolved during this time. The cat's mental status was by now normal and clinical examination was within normal limits. The depressed mental status initially observed was therefore considered likely to be due to the dehydration and hypernatraemia. While hospitalised the patient continued to receive IV crystalloid fluid therapy at maintenance rates. Sodium concentrations were checked twice daily and remained within the RIs.

During the initial 72 h period of hospitalisation, and despite being dehydrated initially, the cat did not drink.

Thoracic radiography and abdominal ultrasonography were performed to exclude third space fluid loss as a cause of hypotonic fluid loss and hypernatraemia. Right lateral and dorsoventral thoracic radiographs were unremarkable. Abdominal ultrasonography identified bilaterally abnormal renal architecture with hypochoic renal cortices and complete loss of corticomedullary

definition. No other abnormalities were seen. Urinalysis obtained by cystocentesis identified hypersthenuria (urine specific gravity 1.038) and haematuria (>100 red blood cells per high power field) with no evidence of infection or inflammation. Although ultrasonographical changes reported were suggestive of chronic renal pathology, given the normal urine concentrating ability, renal failure was excluded as a cause of hypotonic fluid loss and hypernatraemia. There was no evidence of gastrointestinal disease and gastrointestinal fluid loss was excluded.

Assessment of the patient's aldosterone concentration at the time of severe hypernatraemia (170 mmol/l) revealed a physiologically appropriate suppression <20 pmol/l (RI 195–390) excluding hyperaldosteronism. Other causes of sodium gain such as salt ingestion and hypertonic fluid administration were excluded based on the history. The patient had full access to water at all times and given the persistent hypersthenuria documented, central and nephrogenic diabetes insipidus were excluded.

In the light of the initial findings, the patient's hypernatraemia was considered to be secondary to primary adipsia and associated dehydration.

Magnetic resonance imaging of the brain was performed using a 0.4 T unit (Hitachi Aperto). A large (10 × 12 × 12 mm), extra-axial, suprasellar mass was seen, with extension ventrally into the sphenoid bone (Figure 1a). Compared with the surrounding cerebral grey matter the mass was T1 hyperintense and T2 isointense. The mass had a heterogeneous cystic appearance with loculated T1 hypointense foci and was strongly contrast enhancing on T1-weighted sequences in response to IV administration of a gadolinium-based agent (0.01 mg/kg Gadovist [gadobutrol]; Bayer Healthcare Pharmaceuticals) (Figure 1b). The fluid-attenuated inversion recovery sequence identified an irregular hyperintensity surrounding the mass and extending through the right thalamus into the right caudate nucleus rostrally, consistent with peritumoural oedema (Figure 2). Oedema secondary to correction of the patient's hypernatraemia was considered unlikely given the asymmetrical distribution. There was a marked mass effect, with local compression of the thalamus and hypothalamus, mild caudal transtentorial herniation, and mild caudal cerebellar herniation (Figure 3).

Owing to the guarded prognosis, the cat was euthanased.

Post-mortem examination was performed and histopathological assessment of the brain confirmed the presence of a neuroendocrine pituitary macroadenoma (Figure 4). Focal compressing encephalopathy was identified with extensive, bilaterally asymmetric deformation of the ventral diencephalon, vasogenic oedema throughout the pituitary gland, hypothalamus, subthalamus and thalamus, and some degenerative neuronal

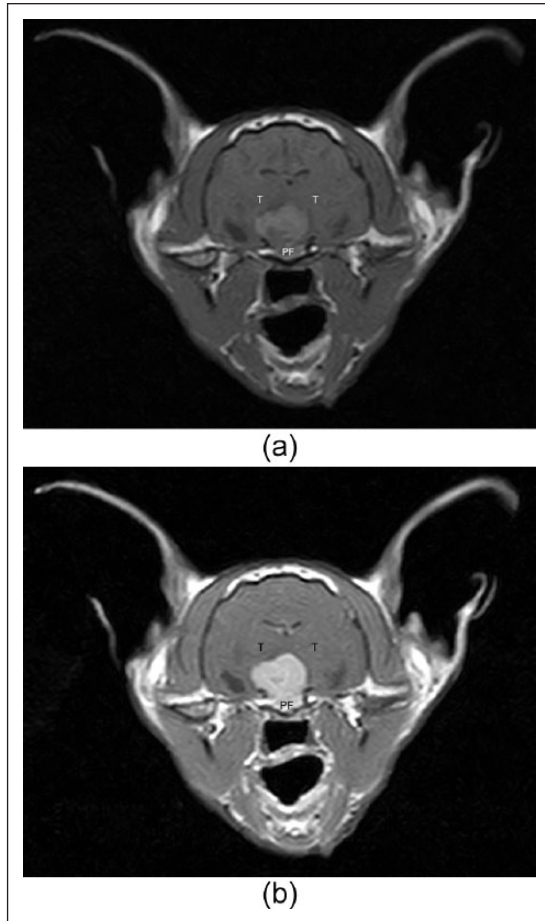

Figure 1 Transverse T1-weighted magnetic resonance images at the level of the pituitary fossa (PF) with (a) pre- and (b) post-contrast (gadolinium) sequences. The suprasellar mass is hyperintense relative to the surrounding parenchyma and strongly contrast enhancing. There is a moderate degree of asymmetrical compression of the thalamus (T)

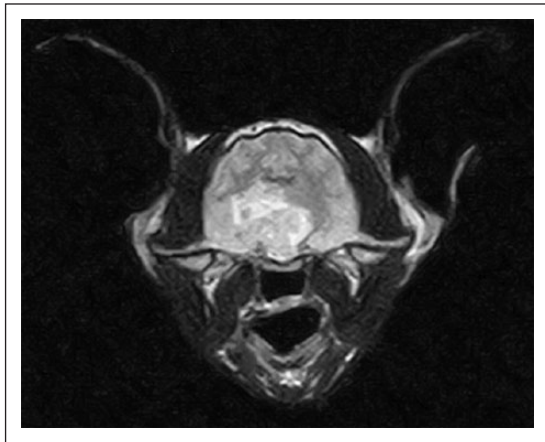

Figure 2 Transverse fluid-attenuated inversion recovery image at the level of the middle cranial fossa. An irregular hyperintensity (consistent with oedema) is seen surrounding the mass and extending into the right thalamus and corona radiata

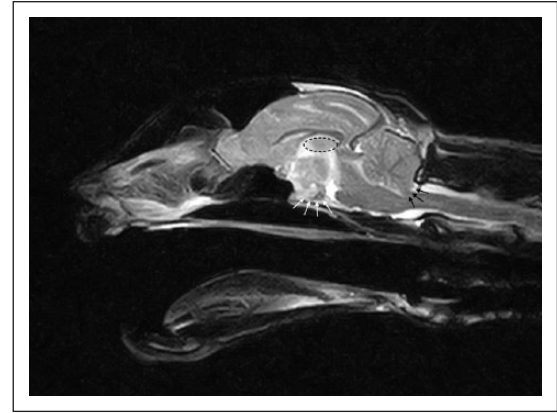

Figure 3 A sagittal T2-weighted magnetic resonance image at the midline. An intracranial mass is seen protruding dorsally from the pituitary fossa (white arrows). The fossa is widened owing to invasion of the sphenoid bone locally. A 'mass effect' is resulting in mild caudal cerebellar herniation through the foramen magnum (black arrows) and compression of the interthalamic adhesion (circled). Mild caudal transtentorial herniation is also seen

changes accompanied by astrogliosis in the hypothalamic nuclei. Renal histopathology identified a bilateral chronic active pyelonephritis and bilateral periurethral lipomatosis.

Although functional assessment of the pituitary gland was not performed ante-mortem, immunohistochemical staining of the tumour cells was positive for chromogranin and synaptophysin, confirming their neuroendocrine origin (Figure 4). Tumour cells did not stain for adrenocorticotropic hormone, somatotropin, somatostatin, prolactin, thyroid-stimulating hormone or luteinising hormone. Therefore, this tumour was considered to be a non-secretory neuroendocrine tumour.

Discussion

Differential diagnoses for hypernatraemia are grouped into those caused by hypotonic fluid loss (eg, renal loss, gastrointestinal loss or third space loss), which is most common in veterinary patients.¹⁶ Less commonly, hypernatraemia is caused by sodium gain (salt ingestion, hypertonic fluid administration, hyperadrenocorticism and hyperaldosteronism) or pure water loss (eg, central or nephrogenic diabetes insipidus, insensible fluid losses or hypodipsia/adipsia).¹⁶

In this case, the patient remained adipsic despite hypernatraemia and dehydration, and having excluded all other differentials of hypernatraemia, a diagnosis of primary adipsia was reached.

In a healthy cat, the normal physiological response to hypovolaemia and hyperosmolality is release of antidiuretic hormone (ADH) and stimulation of thirst. Osmoreceptors in the organum vasculosum of the lamina terminalis and the subfornical organ will, in response to

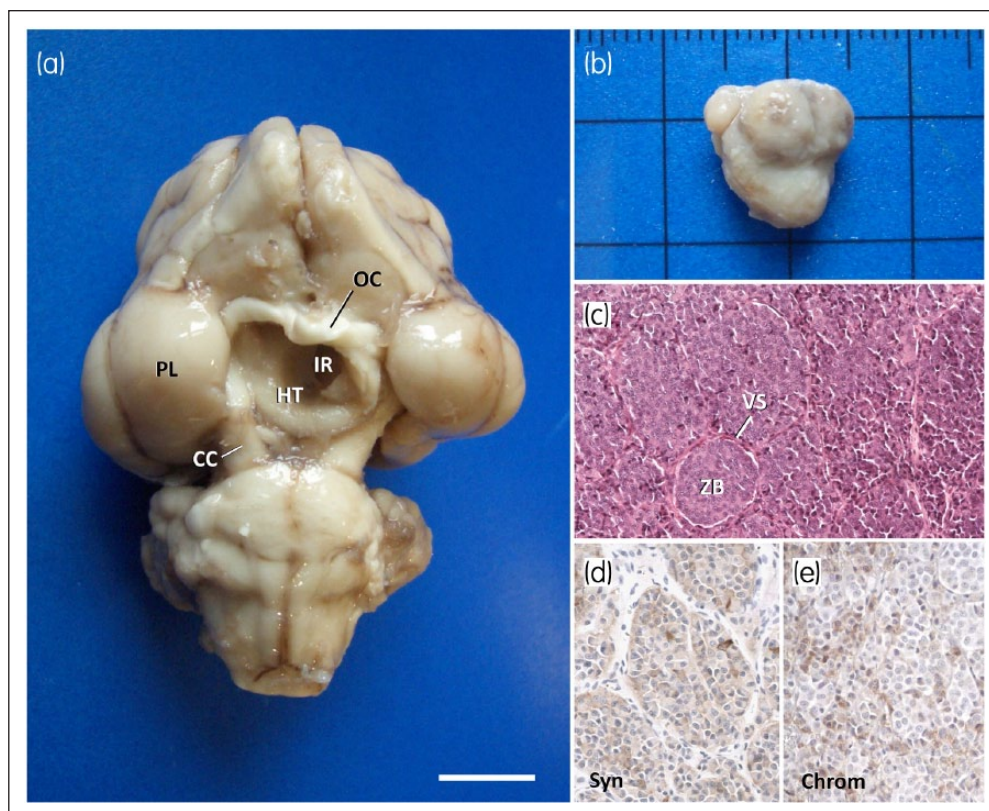

Figure 4 Post-mortem examination. (a) Ventral view of the fixed brain after the tumour had been shelled out. Note the asymmetric impingement on the hypothalamus (HT) and right-sided crus cerebri (CC) with dilation of the infundibular recessus (IR) and oblique caudal compression of the optic chiasm (OC) and tracts. Scale bar = 1 cm. (b) Macroscopic appearance of the pituitary tumour. Scale bar = 0.8 cm. (c) Histology of the mass is characterised by a proliferation of neuroendocrine cells, often confined to Zellballen (ZB), surrounded by vascular septa (VS). Scale bar = 200 µm. (d,e) Tumour cells stain positive for synaptophysin (Syn) and chromogranin (Chrom). Scale bar = 100 µm. PL = piriform lobe

angiotensin II or a rise in plasma osmolality, stimulate the median preoptic nucleus in the hypothalamus (the thirst centre), which will, in turn, cause water seeking and ingestion. Primary adipsia occurs because of a lack of recognition of thirst and in this patient is attributed to compression and damage of the osmoreceptors and the median preoptic nucleus secondary to infiltrative disease.

Pituitary dysfunction resulting in permanent alterations in ADH production and secondary hypernatraemia were excluded in this patient owing to the identification of persistent hypersthenuria, indicating an adequate response to ADH. Some studies evaluating the pathogenesis of hypernatraemia in human patients with hypothalamic dysfunction describe partial central diabetes insipidus and sporadic and paradoxical ADH release, which, along with an increased threshold for thirst centre activity, result in hypernatraemia. This pathomechanism was not evaluated and therefore cannot be fully excluded in this patient.^{17,18}

In relation to the renal pathology documented, it is our hypothesis that chronic pyelonephritis may have

been caused by chronic adipsia and dehydration causing reduced ureteral flow and therefore increasing the risk of ascending urinary tract infection.¹⁹ The clinical significance of the patient's periurethral lipomatosis is not known but it is possible that this, via ureteral compression, might also have predisposed to pyelonephritis.

Conclusions

This is the first reported case of neuroendocrine pituitary macroadenoma with a clinical presentation of primary adipsia and hypernatraemia. Primary adipsia is very rare in cats and this report adds a further differential diagnosis for this presentation, and provides valuable information to an area in which veterinary knowledge is currently lacking.

Funding The authors received no specific grant from any funding agency in the public, commercial or not-for-profit sectors for the preparation of this case report.

Conflict of interest The authors do not have any potential conflicts of interest to declare.

References

- 1 Vandeveld M. **Brain tumors in domestic animals-an overview.** Proceedings of brain tumors in man and animals; Research Triangle Park, NC, US. 1984 Sept 5–6.
- 2 Zaki FA. **Spontaneous central nervous system tumors in the dog.** *Vet Clin North Am Small Anim Pract* 1977; 7: 153–163.
- 3 Troxel MT, Vite CH, Van Winkle TJ, et al. **Feline intracranial neoplasia: retrospective review of 160 cases (1985–2001).** *J Vet Intern Med* 2003; 17: 850–859.
- 4 Zaki FA and Hurvitz AI. **Spontaneous neoplasms of the central nervous system of the cat.** *J Small Anim Pract* 1976; 17: 773–824.
- 5 Morrison JA and Fales-Williams A. **Hypernatremia associated with intracranial B-cell lymphoma in a cat.** *Vet Clin Pathol* 2006; 35: 362–365.
- 6 Dow SW, Fettman MJ, LeCouteur RA and Allen TA. **Hypodipsic hypernatremia and associated myopathy in a hydrocephalic cat with transient hypopituitarism.** *J Am Vet Med Assoc* 1987; 191: 217–221.
- 7 Bach J and Claus K. **Primary hypodipsia in a cat with severe hypernatremia.** *J Feline Med Surg* 2014; 16: 240–242.
- 8 Weingart A, Gruber AD, Kershaw O, et al. **Disturbances of water metabolism in two dogs and one cat with central nervous system disorders.** *Schweiz Arch Tierheilkd* 2013; 155: 463–469.
- 9 Hadley HS and Cuddon PA. **What is your neurological diagnosis?** *J Am Vet Med Assoc* 2008; 233: 39–41.
- 10 Crawford MA, Kittelson MD and Fink GD. **Hypernatremia and adipsia in a dog.** *J Am Vet Med Assoc* 1984; 184: 818–821.
- 11 DiBartola SP, Johnson SE, Johnson GC, et al. **Hypodipsic hypernatremia in a dog with defective osmoregulation of antidiuretic hormone.** *J Am Vet Med Assoc* 1994; 204: 922–925.
- 12 Sullivan SA, Harmon BG, Purinton PT, et al. **Lobar holoprosencephaly in a Miniature Schnauzer with hypodipsic hypernatremia.** *J Am Vet Med Assoc* 2003; 223: 1783–1787.
- 13 Miyama TS, Iwamoto E, Umeki S, et al. **Magnetic resonance imaging and clinical findings in a miniature Schnauzer with hypodipsic hypernatremia.** *J Vet Med Sci* 2009; 71: 1387–1391.
- 14 Mackay BM and Curtis N. **Adipsia and hypernatraemia in a dog with focal hypothalamic granulomatous meningoencephalitis.** *Aust Vet J* 1999; 77: 14–17.
- 15 Dugger DT, Mellema MS, Hopper K, et al. **Comparative accuracy of several published formulae for the estimation of serum osmolality in cats.** *J Small Anim Pract* 2013; 54: 184–189.
- 16 DiBartola SP. **Disorders of sodium and water: hypernatremia and hyponatremia.** In: DiBartola SP (ed). *Fluid therapy in small animal practice.* 4th ed. St Louis, MO: Saunders/Elsevier, 2012, pp 45–79.
- 17 Fukagawa A, Ishikawa SE, Saito T, et al. **Chronic hypernatremia derived from hypothalamic dysfunction: impaired secretion of arginine vasopressin and enhanced renal water handling.** *Endocrinol J* 2001; 48: 233–239.
- 18 Hayashi T, Murata M, Saito T, et al. **Pathogenesis of chronic hypernatremia with dehydrated and non-dehydrated states in hypothalamic space-occupying lesions.** *Endocrinol J* 2008; 55: 651–655.
- 19 Hagen P, Hobish A, Guggenbichler JP, et al. **Correlation of vesico-ureteral reflux and recurrent urinary tract infections with increased bacterial adherence.** *Urologe A* 1992; 31: 186–188.