

## Feline vertebral angiomatosis: two cases

Authors: Frizzi, Massimo, Ottolini, Nicola, Spigolon, Claudia, and

Bertolini, Giovanna

Source: Journal of Feline Medicine and Surgery Open Reports, 3(2)

Published By: SAGE Publishing

URL: https://doi.org/10.1177/2055116917744127

BioOne Complete (complete.BioOne.org) is a full-text database of 200 subscribed and open-access titles in the biological, ecological, and environmental sciences published by nonprofit societies, associations, museums, institutions, and presses.

Your use of this PDF, the BioOne Complete website, and all posted and associated content indicates your acceptance of BioOne's Terms of Use, available at <a href="https://www.bioone.org/terms-of-use">www.bioone.org/terms-of-use</a>.

Usage of BioOne Complete content is strictly limited to personal, educational, and non - commercial use. Commercial inquiries or rights and permissions requests should be directed to the individual publisher as copyright holder.

BioOne sees sustainable scholarly publishing as an inherently collaborative enterprise connecting authors, nonprofit publishers, academic institutions, research libraries, and research funders in the common goal of maximizing access to critical research.





# Feline vertebral angiomatosis: two cases

# Massimo Frizzi<sup>1</sup>, Nicola Ottolini<sup>3</sup>, Claudia Spigolon<sup>4</sup> and Giovanna Bertolini<sup>2</sup>

Journal of Feline Medicine and Surgery Open Reports

1-4

© The Author(s) 2017 Reprints and permissions: sagepub.co.uk/journalsPermissions.nav DOI: 10.1177/2055116917744127 journals.sagepub.com/home/jfmsopenreports

This paper was handled and processed by the European Editorial Office (ISFM) for publication in *JFMS Open Reports* 



#### **Abstract**

Case series summary Two cats aged between 1 and 2 years were presented for paraparesis, general discomfort, back pain and urinary retention. Extradural spinal cord compression at the level of T4 and T8 was evident on CT examination and on MRI. Hemilaminectomy and partial corpectomy were performed to achieve spinal cord decompression. Histopathology of the abnormal bone tissue was suggestive of vertebral angiomatosis. After initially worsening, both cats recovered their normal gait and functional urination. Both cats have been followed-up for >1 year, without any recurrence.

Relevance and novel information This is the first report of vertebral angiomatosis with complete data (CT, MRI, surgical procedures, histopathology and >1 year follow-up) and provides important information about the prognosis of this rare vascular malformation.

Accepted: 27 October 2017

#### Introduction

Vertebral angiomatosis is a rare vascular malformation with few cases reported in the literature. 1-5 In dogs several forms of angiomatosis have been reported including cutaneous, 6,7 cardiac, 8 meningeal, 9 skeletal 10 and multisystemic forms, 11 whereas in cats it is a little-known disorder. 12 In terms of spinal cord disease in cats or, in general, neurological disorders in feline species, this disease has not previously been considered. 13-15 In the seven previously reported cases, only three cats survived the surgical decompression, with a maximum follow-up of 4 months. 1,2 Only one case had both CT and MRI carried out. 4

### Case series description

#### Case 1

A 2-year-old neutered, female, domestic shorthair cat presented with a 1 month history of difficulty walking, pain of unknown origin and general discomfort. The use of steroidal and non-steroidal anti-inflammatory drugs (NSAIDs) improved the clinical signs temporarily. The general physical examination was normal, whereas neurological examination revealed paraparesis, diffuse back pain and urinary retention with bladder distension. No

abnormality was noted on blood and urine analysis. Serological tests for toxoplasmosis, feline leukaemia virus (FeLV) and feline immunodeficiency virus (FIV) were negative. On digital radiography an irregular T8 profile appeared in lateral view. The cat underwent a CT scan and MRI. General anaesthesia was induced with a combination of methadone (Semfortan; Dechra), midazolam (Ipnovel; Roche) and dexmedetomidine (Dexdomitor; Orion Pharma) and maintained with isoflurane (Isoflo; Zoetis). The CT scan was performed with a 64 slice double gentry scanner (Somaton Definition Flash; Siemens), in the transverse, coronal and sagittal planes, with a bone algorithm, whereas MRI was

<sup>1</sup>Surgery Department, San Marco Veterinary Clinic, Padua, Italy <sup>2</sup>Imaging Department, San Marco Veterinary Clinic, Padua, Italy <sup>3</sup>Internal Medicine Department, San Marco Veterinary Clinic, Padua, Italy

<sup>4</sup>Anesthesiology Unit, San Marco Veterinary Clinic, Padua, Italy

#### Corresponding author:

Massimo Frizzi DVM, Surgery Department, San Marco Veterinary Clinic, Via Sorio 114/c, 35141 Padua, Italy Email: massimodoc@gmail.com

Creative Commons Non Commercial CC BY-NC: This article is distributed under the terms of the Creative Commons

Attribution-NonCommercial 4.0 License (http://www.creativecommons.org/licenses/by-nc/4.0/) which permits non-commercial use, reproduction and distribution of the work without further permission provided the original work is attributed as specified on the SAGE and Open Access pages (https://us.sagepub.com/en-us/nam/open-access-at-sage).

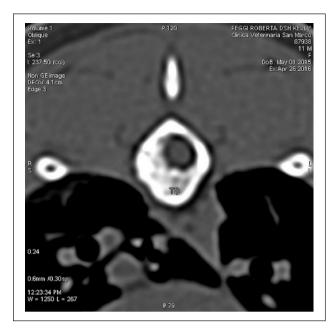

**Figure 1** CT scan, transverse plane: abnormal right-sided sponge-like vertebral bone proliferation with soma and arch extension at T8 level (case 1)

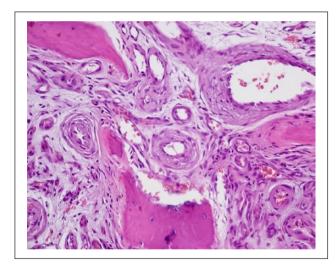

**Figure 2** Histopathological section of the bone lesion, stained with haematoxylin and eosin. Note the new bone formation with marked benign proliferations of well-differentiated, small-calibre blood vessels (case 1)

performed with a 0.4 Tesla open magnet (Aperto Lucent, SN, X418; Hitachi) in T1-weighted sagittal and transverse planes, T2-weighted sagittal, dorsal and transverse planes, T2 fluid-attenuated inversion recovery (FLAIR) dorsal plane and 3D T1 transverse plane. T1 images in the transverse plane and T2 FLAIR images were also acquired following administration of intravenous contrast (0.1 mmol/kg gadodiamide [Omniscan; GE Healthcare]). The CT scan showed a right-sided bone proliferation (attenuation value of 709 Hounsfield units

[Hu] vs 368 Hu for the normal adjacent bone) at the T8 level, extending from the right vertebral arch to the cranial right articular facet and pedicle, in the T7–T8 intervertebral space.

MRI confirmed an extradural lesion with a hyperintense pattern on T2 images (relative to spinal cord) with irregular enhancement after contrast injection. No focal myelopathy was detected. Right hemilaminectomy was performed, covering the whole T8 vertebral arch. The intraoperative appearance confirmed the sponge-like proliferation. Bleeding was controlled using a jelly sponge, followed by routine closure. Bone tissue was examined for histopathology and culture sensitivity. No bacterial growth was seen. Histopathology revealed bone fibrosis with benign proliferations of well-differentiated, small-calibre, arterial and venous blood vessels, consistent with vertebral angiomatosis.

After initially worsening, the cat recovered its normal gait, walking and urinary function on day 15 after surgery. Currently, 1.5 years after surgery, no clinical signs are visible.

#### Case 2

A 22-month-old neutered, female Siamese cat presented with a 1 month history of movement reluctance and difficult defaecation. The use of NSAIDs had not improved the clinical signs. The general examination was normal. The neurological examination revealed paraparesis, back pain in the thoracic region and urinary retention with bladder distension. No abnormality was noted on blood and urine analysis except low thyroid-stimulating hormone, total thyroxine and free thyroxine levels (free triiodothyronine [T3]/reverse free T3 normal) and a high plasma cortisol concentration, consistent with euthyroid sick syndrome and chronic pain. Serological tests for toxoplasmosis, FeLV and FIV were negative. On digital radiography an irregular T4 profile appeared in the lateral and dorsoventral view. The cat underwent a CT scan and MRI. General anaesthesia was induced using the same protocol as in case 1 and the CT and MRI were carried out using the same methods as in case 1. The CT scan showed a left-sided bone proliferation (attenuation value of 651 Hu vs 351 Hu for the normal adjacent bone) at the T4 level, extending from T3 to T5 and covering the soma of T4. MRI confirmed an extradural lesion, displacing the spinal cord dorsally and contralaterally, with a hyperintense pattern on T2 images (relative to spinal cord) and irregular enhancement after contrast injection. A small focal myelopathy was detected.

Two left hemilaminectomies were performed, covering the T3–T4 and T4–T5 intervertebral spaces, with partial corpectomy of T4. The intraoperative appearance confirmed a sponge-like proliferation. Bleeding was controlled using a jelly sponge and routine closure was performed. Bone tissue was examined for histopathology

Frizzi et al 3

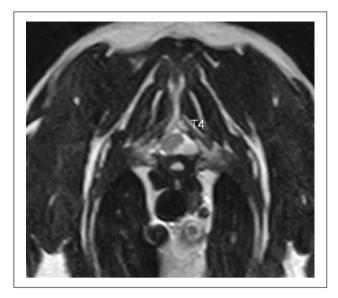

**Figure 3** MRI scan, T2-weighted, transverse plane: a leftsided extradural lesion at the T4 level, with a hyperintense pattern (relative to spinal cord). Note the dorsal and contralateral spinal cord displacement (case 2)

and culture sensitivity. No bacterial growth was seen. Histopathology revealed new bone formation with marked benign proliferations of well-differentiated, small-calibre, arterial and venous blood vessels, consistent with vertebral angiomatosis.

In this case, serious clinical worsening led to non-ambulatory paraparesis. Despite this situation, the cat had recovered its normal gait, walking and urinary function 2 months after surgery. Currently, 1 year after surgery, no clinical signs are present.

#### **Discussion**

Angiomatosis is a rare condition in cats that is characterised by benign proliferations of well-differentiated blood vessels. While the pathogenesis is not understood, based on its histological appearance and CT/MRI, the vertebral angiomatosis can be considered as a solitary intraosseus vascular congenital malformation with arteriovenous shunts and without systemic involvement. Too, despite its common use in previous studies, the term angiomatosis is not properly used to describe this lesion.

The age of presentation has previously been stated to be between 1 and 2 years,<sup>1–3</sup> except for one case that was 3.5 years of age on presentation.<sup>4</sup> The clinical presentation is quite similar in all cases with a history of chronic back pain, discomfort and difficulty walking.<sup>1–4</sup> The neurological condition always includes different degrees of paraparesis and proprioceptive deficits.<sup>1–4</sup> In our cases urinary retention with bladder distension were also present. There does not appear to be any correlation with

FIV/FeLV infections, as 4/7 previously reported cases were negative, 1-3 as were our two cases. A radiograph does not allow for a precise diagnosis but enables identification of the pathological site.1-4 The CT and MRI appearance of the lesion is similar in all cases; CT shows a bone proliferation, with a different density to healthy bone,3 and MRI shows a T2-weighted hyperintense (relative to spinal cord) extradural lesion with irregular enhancement.<sup>4</sup> The vertebral site of previous cases was always in the thoracic region, 1-3 except for one case (the 3.5-year-old cat)<sup>4</sup> and the bone proliferation may extend to the vertebral body, arch, articular facets and pedicle<sup>1-4</sup> but never to the spinous process, as in other feline vertebral bone disorders (eg, osteochondromatosis). Culture sensitivity, when performed, is always negative.<sup>3</sup> Histopathology is similar and repeatable in all cases.<sup>1–4</sup> Surgery was performed in 5/7 previous cases reported in the literature.1-4 In one case the cat was euthanased during surgery,<sup>4</sup> one case died 2 h later<sup>3</sup> and surgery was only successful in three cases. 1,2 Unfortunately, the followup of these previous cases only lasted up to 4 months.<sup>1,2</sup> Our two cases were followed up for at least 12 months, with initial worsening after surgery but complete recovery of ambulatory and urinary functions. This provides important information about the long-term prognosis of this rare condition.

#### **Conclusions**

In cases of young cats with back pain, paraparesis and urinary retention, vertebral angiomatosis should be included in the list of differential diagnoses, particularly when a thoracic vertebral bone lesion is suspected on radiographs. The combination of CT and MRI enables a precise preoperative diagnosis, owing to well-defined and repeatable imaging. The long-term prognosis after surgical treatment is good, despite any initial worsening. The correlation with retrovirus infections appears inconsistent. Histology is mandatory to confirm the diagnosis.

**Acknowledgements** We thank the Histopathology Laboratory of San Marco Clinic for its essential contribution.

**Conflict of interest** The authors declared no potential conflicts of interest with respect to the research, authorship, and/ or publication of this article.

**Funding** The authors received no financial support for the research, authorship, and/or publication of this article.

#### References

- 1 Wells MY and Weisbrode SE. Vascular malformation in the thoracic vertebrae of three cats. *Vet Pathol* 1987; 24: 360–361.
- 2 Kloc PA, Scrivani PV, Barr SC, et al. Vertebral angiomatosis in a cat. Vet Radiol Ultrasound 2001; 42: 42–45.

- 3 Schur D, Rademacher N, Vasanjee S, et al. **Spinal cord compression in a cat due to vertebral angiomatosis**. *J Feline Med Surg* 2010; 12: 179–182.
- 4 Ricco C, Bouvy B, Gomes E, et al. Lumbar vertebral angiomatosis in a cat: a clinical case. *Rev Med Vet* 2015; 166: 332–335.
- 5 Melendez-Lazo A, Ros C, De La Fuente C, et al. What is your diagnosis? Vertebral mass in a cat. Vet Clin Pathol 2017; 46: 185–186.
- 6 Kim Y, Reinecke S and Malarkey E. Cutaneous angiomatosis in a young dog. *Vet Pathol* 2005; 42: 378–381.
- 7 Olivieri L, Nardini G, Pengo G, et al. Cutaneous progressive angiomatosis on the muzzle of a dog treated by laser photocoagulation therapy. *Vet Dermatol* 2010; 21: 517–521.
- 8 Larionov PM, Sergeevichev DS, Chernyavskii AM, et al. Angiomatosis and ectopic ossification in the dog myocardial after intramyocardial implantation of autologous bone marrow mononuclear in experimental coronary disease. Bull Exp Biol Med 2009; 147: 644–649.
- 9 Bishop TM, Morrison J, Summers BA, et al. Meningioangiomatosis in young dogs: a cases series and literature review. J Vet Intern Med 2004; 18: 522–528.

- 10 Kurocki K, Britt LG, Franklin SP, et al. **Skeletal-extraskeletal angiomatosis in a dog.** *Vet Pathol* 2010; 47: 944–947.
- 11 De K, Uchida N, Iyori K, et al. **Multisystem progressive** angiomatosis in a dog resembling blue rubber bleb nevus syndrome in humans. *J Small Anim Pract* 2013; 54: 201–204.
- 12 Julie C. Invasive cutaneous angiomatosis and thrombocytopenia in a cat. *J Am Vet Med Assoc* 2009; 234: 381–384.
- 13 Marioni-Henry K, Vite CH, Newton AL, et al. Prevalence of diseases of the spinal cord of cats. J Vet Intern Med 2004; 18: 851–858.
- 14 Bradshaw JM, Pearson GR and Gruffydd-Jones TJ. A retrospective study of 286 cases of neurological disorders of the cat. J Comp Pathol 2004; 131: 112–120.
- 15 Gonçalves R, Platt SR, Liabres-Diaz FJ, et al. Clinical and magnetic resonance imaging findings in 92 cats with clinical signs of spinal cord disease. J Feline Med Surg 2009; 11: 53–59.
- 16 Leu HJ. Pathomorphology of vascular malformations. Analysis of 310 cases. Int Angiol 1990; 9: 147–154.
- 17 Singh R, Lucke-Wold B, Gyure K, et al. A review of vascular abnormalities of the spine. *Ann Vasc Med Res* 2016; 3: 1045.