



Localization of Ghrelin-Producing Cells in the Stomach of the Rainbow Trout (*Oncorhynchus mykiss*)

Authors: Sakata, Ichiro, Mori, Tsukasa, Kaiya, Hiroyuki, Yamazaki, Mami, Kangawa, Kenji, et al.

Source: Zoological Science, 21(7) : 757-762

Published By: Zoological Society of Japan

URL: <https://doi.org/10.2108/zsj.21.757>

BioOne Complete (complete.BioOne.org) is a full-text database of 200 subscribed and open-access titles in the biological, ecological, and environmental sciences published by nonprofit societies, associations, museums, institutions, and presses.

Your use of this PDF, the BioOne Complete website, and all posted and associated content indicates your acceptance of BioOne's Terms of Use, available at www.bioone.org/terms-of-use.

Usage of BioOne Complete content is strictly limited to personal, educational, and non - commercial use. Commercial inquiries or rights and permissions requests should be directed to the individual publisher as copyright holder.

BioOne sees sustainable scholarly publishing as an inherently collaborative enterprise connecting authors, nonprofit publishers, academic institutions, research libraries, and research funders in the common goal of maximizing access to critical research.

Localization of Ghrelin-Producing Cells in the Stomach of the Rainbow Trout (*Oncorhynchus mykiss*)

Ichiro Sakata¹, Tsukasa Mori², Hiroyuki Kaiya³, Mami Yamazaki¹, Kenji Kangawa³, Kinji Inoue¹ and Takafumi Sakai^{1*}

¹Department of Regulation Biology, Faculty of Science, Saitama University, 255 Shimo-ohkubo, Saitama 338-8570, Japan

²Department of Marine Science and Resources College of Bioresource Sciences, Nihon University, Fujisawa, Kanagawa 252-8510, Japan

³Department of Biochemistry, National Cardiovascular Center Research Institute, Suita, Osaka 565-8565, Japan

ABSTRACT—Ghrelin, an endogenous ligand for the growth hormone secretagogue receptor (GHS-R), was isolated from the rat stomach and determined to be *n*-octanoylated 28-amino-acid peptide. In this study, we studied the distribution of ghrelin-producing cells (ghrelin cells) in the gastrointestinal tract of male and female rainbow trout (*Oncorhynchus mykiss*) by immunohistochemistry using N-terminal region-recognizing antibody and also by *in situ* hybridization using a trout ghrelin-specific cRNA probe. Ghrelin cells were found in the mucosal layer of the stomach but not in the myenteric plexus, and no ghrelin cells were observed in other regions of the gastrointestinal tract. Ghrelin cells could be classified into two types: closed- and opened-type cells. The density of ghrelin cells increased gradually in the direction from the cardiac to pyloric portions of the stomach in both sexes. The number of ghrelin cells per unit area seemed to be higher in females than in males. In conclusion, trout ghrelin cells exist in the stomach and are classified into two types of cells, closed- and opened-type cells.

Key words: ghrelin, rainbow trout, stomach, immunohistochemistry, *in situ* hybridization

INTRODUCTION

Ghrelin, a brain-gut peptide, was recently isolated from the rat and human stomach as an endogenous ligand for the growth hormone secretagogue receptor (GHS-R), and it has been shown to have a unique molecular structure, *n*-octanoyl acylation at the third serine residue (Kojima *et al.*, 1999). It has been shown that this peptide exists in two forms: *n*-octanoyl ghrelin, a physiological active form, and des-*n*-octanoyl ghrelin, an inactive form (Hosoda *et al.*, 2000). Ghrelin stimulates GH secretion from the anterior pituitary gland (Kojima *et al.*, 1999; Seoane *et al.*, 2000; Wren *et al.*, 2000; Yamazaki *et al.*, 2002), food intake (Asakawa *et al.*, 2001b; Nakazato *et al.*, 2001), gastric acid secretion (Masuda *et al.*, 2000; Date *et al.*, 2001), gastric motor activity (Masuda *et al.*, 2000) and insulin secretion (Adeghate *et al.*, 2002; Lee *et al.*, 2002) in the rat. Moreover, in mammals, ghrelin and GHS-R are known to exist in

central and peripheral organs, including the hypothalamus, pituitary gland, heart, stomach, intestine, kidney, testis and ovary (Gnanapavan *et al.*, 2002), and it is thought that ghrelin regulates energy homeostasis, reproduction, gastrointestinal and cardiovascular functions.

Ghrelin has recently been identified in many species other than mammals, including birds (Kaiya *et al.*, 2002) and amphibians (Kaiya *et al.*, 2001). Ghrelin in chicken consists of 26 amino acids, in which the third serine residue is also *n*-octanoylated or *n*-decanoylated as it is in mammals. On the other hand, in the bullfrog, its third serine residue is replaced by threonine and is modified by *n*-octanoic acid. Ghrelin in the stomachs of goldfish (Unniappan *et al.*, 2002b), tilapia (Kaiya *et al.*, 2003c) and Japanese eel (Kaiya *et al.*, 2003b) has also been shown to be modified by *n*-octanoic and decanoic acid at the third serine with an amidated C-terminal region. Recently, Kaiya *et al.* (2003a) purified ghrelin from the stomach of the rainbow trout (*Oncorhynchus mykiss*) and showed that four isoforms of ghrelin are produced through the amidation of alternatively spliced ghrelin gene products and that its third serine residue is also modified by octanoic acid or decanoic acid. The N-terminal

* Corresponding author: Tel. +81-48-858-3422;
Fax. +81-48-858-3422.
E-mail: tsakai@post.saitama-u.ac.jp

region of rainbow trout ghrelin is highly conserved with those in other species, including mammalian species, and it has been demonstrated that ghrelin are involved in GH release in the rainbow trout.

The distribution of ghrelin cells in the gastrointestinal tract has been determined in many animals by immunohistochemical analysis (Date *et al.*, 2000; Hayashida *et al.*, 2001; Sakata *et al.*, 2002a; Wada *et al.*, 2003). Ghrelin cells are most abundant in the stomach, and there are a few cells in the small and large intestines. In this study, we studied the distribution of ghrelin-producing cells in the gastrointestinal tract of rainbow trout by immunohistochemistry (IHC) using an antibody that recognizes rat N-terminal regions of ghrelin and by *in situ* hybridization (ISH) using the trout-specific cRNA probe.

MATERIALS AND METHODS

Animals and Tissue Preparations

Adult male and female rainbow trout (*Oncorhynchus mykiss*) weighing 1467–3715 g were used in this study. The fish were allowed food once per day until they left the pellets and were kept in water at 15°C. The three parts of the stomach (cardiac portion, biliary sac, pyloric portion), intestine and pyloric cecum (Fig. 1.) were quickly removed and were fixed in 4% paraformaldehyde in 50 mM phosphate buffer (PB) overnight. The tissue blocks were dehydrated with an ascending ethanol series and immersed in xylene and then embedded in PARAPLAST PLUS (TYCO HEALTHCARE, Mansfield, MA, USA). Serial sections (7 µm thick) were made and mounted on silane (ShinEtsu Chemicals, Tokyo, Japan)-coated slides. All procedures used in this study were performed in accordance with institutional guidelines for animal care at Saitama University.

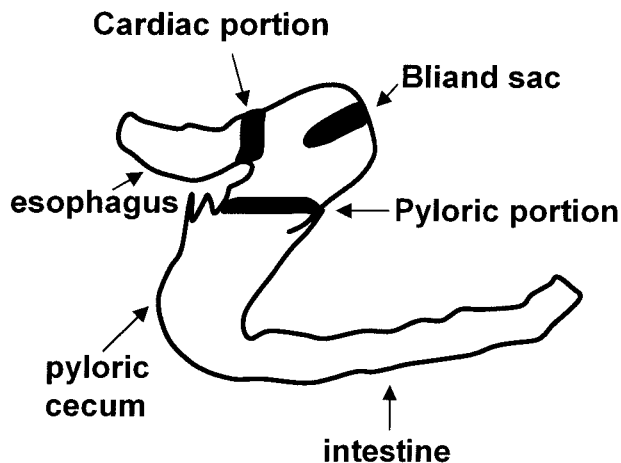

Fig. 1. Scheme of sampling portions in the trout gastrointestinal tract. Three parts of the stomach, cardiac portion, biliary sac and pyloric portion, were used for IHC and ISH.

Immunohistochemistry

Immunohistochemical detection of ghrelin cells using rabbit anti-ghrelin serum (# 603) was carried out by the ABC method. The production and specificity of the anti-ghrelin serum used in this study were previously reported (Hosoda *et al.*, 2000). This anti-serum recognizes the N-terminal region of ghrelin and reacts with the octanoylated form of ghrelin, physiological active ghrelin. Immunohistochemical staining was performed basically according to the

previously reported procedure (Sakata *et al.*, 2002a). Briefly, the sections were deparaffinized with xylene and rehydrated through descending concentrations of ethanol. Next, the sections were treated with 0.5% sodium metaperiodate to block endogenous peroxidase for 15 min at room temperature and then incubated with 1% normal horse serum and 0.4% TritonX-100 in PBS for 1 h. After washing with PBS for 15 min, the sections were incubated overnight with anti-ghrelin serum diluted 1:50000 in PBS. After washing with PBS, a second incubation was carried out for 2 h with biotin-conjugated anti-rabbit IgG serum (Vectastain ABC kit; Vector, Burlingame, CA, USA) diluted 1:300 with PBS. After washing with PBS, the sections were incubated for 30 min with an avidin-biotin-peroxidase complex (Vector) prepared according to the manufacturer's instructions and were washed with PBS for 15 min. The sections were reacted in 0.02% 3, 3'-diaminobenzidine-tetrachloride (DAB) mixed with 0.006% hydrogen peroxide (H₂O₂) in 0.05 M Tris-HCl, pH 7.6, for 1–3 min to detect immunostaining. After washing with distilled water, the sections were dehydrated with a graded ethanol series, cleared in xylene, mounted with Entellan (Merck, Darmstadt, Germany), and viewed under a light microscope (BX60, OLYMPUS, Tokyo, Japan). All of the incubations were carried out in a humidity chamber at room temperature.

In situ hybridization

The sections were deparaffinized with xylene, and rehydrated through descending concentrations of ethanol, and washed twice with PBS for 15 sec. The sections were then washed with PBS, treated with 16 µg/ml proteinase K for 30 min at 37°C, and fixed with 4% paraformaldehyde in 0.067 M PB, pH 7.4. After washing with PBS for 1 min, the sections were incubated with 0.2 M HCl in water and then washed with PBS for 1 min. The sections were treated with 0.1 M triethanolamine-HCl, pH 8.0, for 1 min and 0.25% acetic anhydride in 0.1 M triethanolamine for 10 min, washed with PBS for 1 min, immersed in a graded ethanol series (70%, 80% and 90%) for 15 sec each and then immersed twice in 100% ethanol for 15 sec, and dried for 20 min. Digoxigenin (DIG)-labeled anti-sense and sense trout ghrelin cRNA probes (GenBank accession No. AB096919, nucleotides 1-490) were synthesized using a labeling kit (Roche Diagnostics GmbH, Mannheim, Germany) with SP6 or T7 RNA polymerases. The probes were diluted to 2 ng/µl with hybridization buffer (50% formamide, 3×SSC, 0.12 M DEPC-treated PB, pH 7.4, 1×Denhardt solution, 125 µg/ml tRNA, 0.1 mg/ml sonicated salmon sperm DNA, and 10% dextran sulfate) and dropped on the tissue sections. A sense RNA probe was used as a negative control. The sections were covered with PARAFILM (American National Can, CHICAGO, IL, USA) and incubated for 16 h at 42°C in a humid chamber. The covers were removed by soaking the slides in 5×SSC and immersing in 2×SSC containing 50% formamide for 30 min. The sections were then treated with TNE (10 mM Tris-HCl, pH 7.6, 500 mM NaCl, 1 mM EDTA, pH 8.0) for 10 min and next with RNase A (5 µg/ml in TNE) for 30 min at 37°C. The sections were immersed in TNE for 10 min at 37°C and washed with 2×SSC for 20 min at 55°C and then with 0.2×SSC for 20 min, each twice, at 55°C. The sections were incubated for 5 min in buffer-1 (100 mM Tris-HCl, pH 7.5, 150 mM NaCl, 0.01% tween 20), immersed in 1.5% blocking reagent (Roche Diagnostics GmbH, Mannheim, Germany) in buffer-1 for 1 h at 37°C, and then washed in buffer-1 for 5 min. After washing, the sections were incubated with an alkaline phosphatase-conjugated anti-DIG antibody (Roche Diagnostics GmbH, Mannheim, Germany) diluted 1:2,000 in buffer-1. The sections were then washed in buffer-1 for 15 min twice and in buffer-2 (100 mM Tris-HCl, pH 9.5, 100 mM NaCl, 50 mM MgCl₂) for 3 min. A chromagen solution (337 µg/ml 4-nitroblue tetrazolium chloride (NBT) and 175 µg/ml 5-bromo-4-chloro-3-indolyl-phosphate (BCIP) in buffer-2) was added, and the sections were incubated until a visible signal was detected. The reaction was stopped by adding a reaction stop solution (10 mM Tris-HCl, pH 7.6, 1 mM EDTA, pH

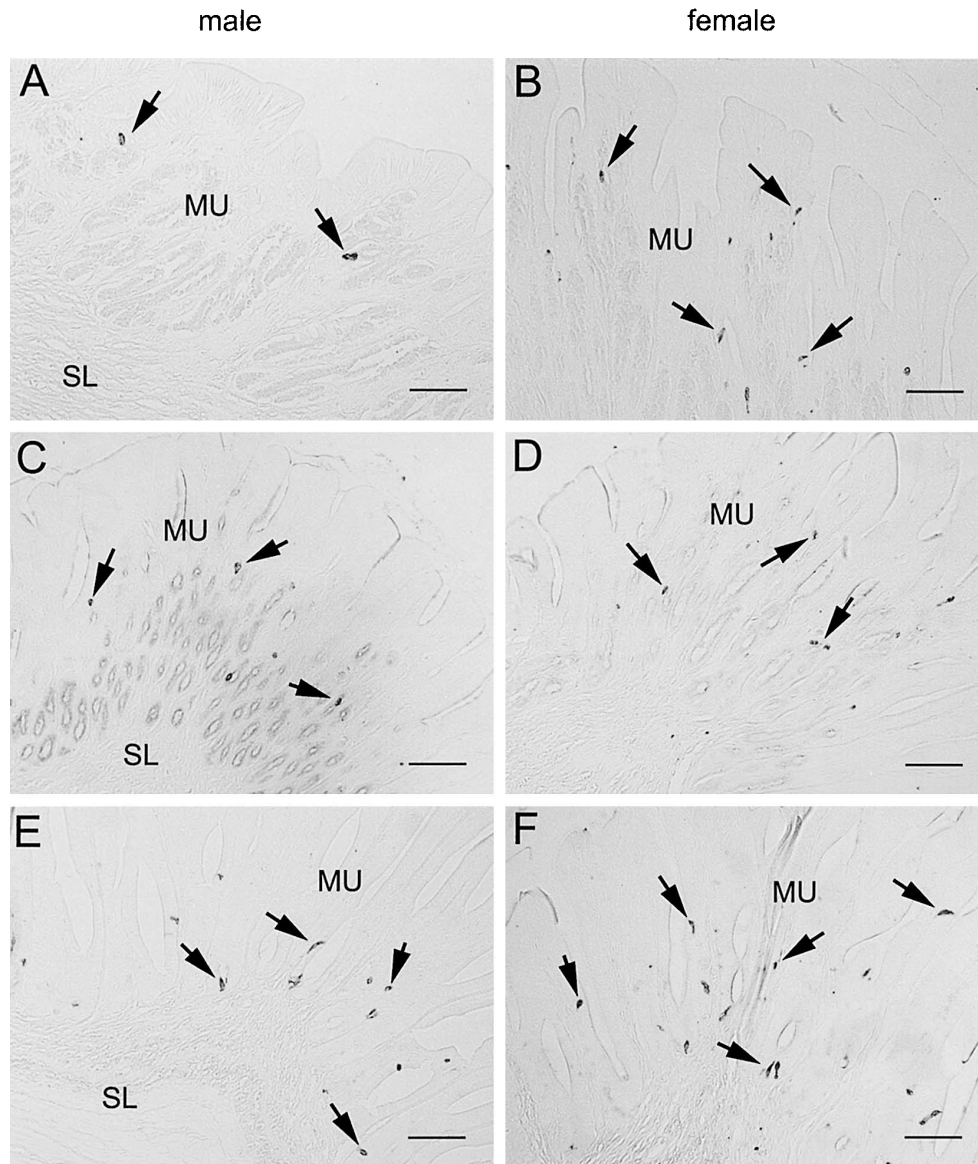

Fig. 2. Microphotographs of ghrelin-ip cells in the trout stomach by the immunohistochemistry. Ghrelin-ip cells were only found in the mucosal layer and were observed throughout the stomach (A, B; cardiac portions, C, D; bliand sac, E, F; pyloric portions) in the male trout (A, C, E) and female trout (B, D, F). The number of ghrelin-ip cells in the stomach increased gradually in the direction to the pyloric portions of the stomach in both sexes. MU, mucosa; SL, smooth muscle layer; (A–F) bar: 100 μ m

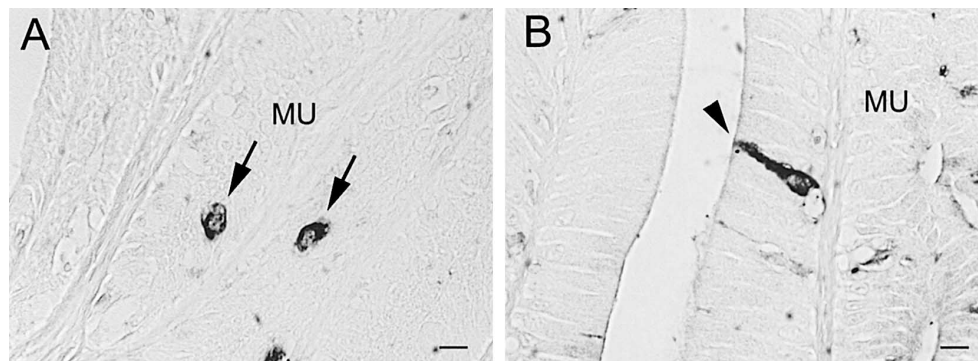

Fig. 3. High magnification of ghrelin-ip cells in the male trout stomach by the immunohistochemistry. Ghrelin-ip cells can be classified into two types: closed-type endocrine cells (arrows, A) and opened-type endocrine cells (arrowheads, B), processes of which extended to the gut lumen. MU, mucosa, (A, B) bar: 10 μ m

8.0). The sections were washed with PBS, mounted with 90% glycerol in PBS, and then viewed and photographed under a light microscope (BX60, OLYMPUS, Tokyo, Japan). In this study, instead of DEPC-treated water we used Gengard water (Gradient A10, Millipore, Tokyo, Japan) as an RNase-free water.

Morphometric analysis

The densities of ghrelin-immunopositive (ghrelin-ip) cells in the three regions of the rainbow trout stomach were estimated. After taking digital photographs under a light microscope with a digital camera (DP70, OLYMPUS, Tokyo, Japan), the number of ghrelin-ip cells in each section was counted and the area of the mucosal layer in each section was measured using a computerized image analysis program, Scion Image (Scion Corporation, Frederick, MD, USA). The ghrelin cell density was calculated as the number of

immunopositive mucosal cells per unit area (cells/mm²). All of the data are expressed as means±S. E. Three fishes were used in this study, and five independent areas were measured in each portion. The differences between cell densities were evaluated using Fisher's least significant difference with StatView statistics software (SAS Institute, Cary, NC, USA). $p < 0.05$ was considered statistically significant.

RESULTS

Localization of ghrelin cells in the stomach

Ghrelin-ip cells were found in the mucosal layer of both male and female trout stomachs but not in the myenteric plexus (Fig. 2A–F), and no ghrelin-ip cells were observed in

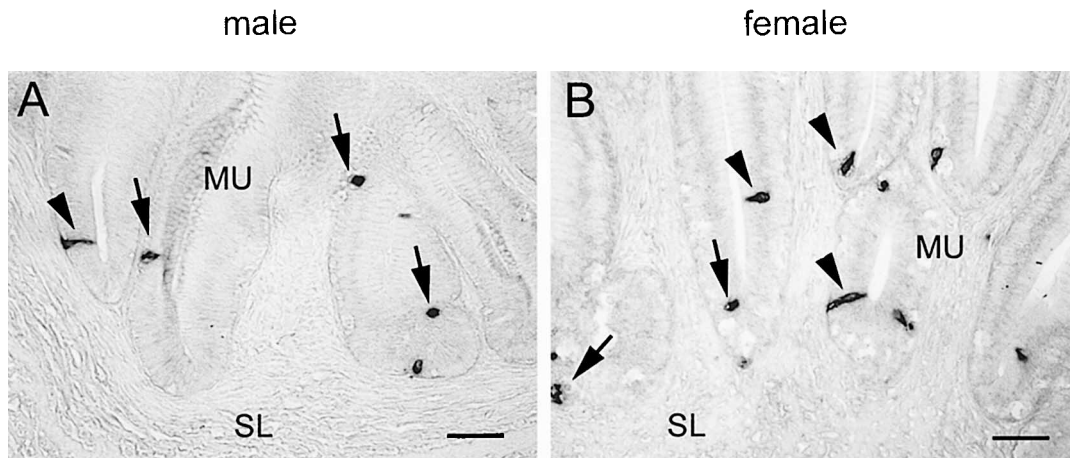

Fig. 4. Microphotographs of ghrelin-ex cells in the trout stomach. (A) Ghrelin-ex cells in the male stomach. (B) Ghrelin-ex cells in the female stomach. The numbers and distribution patterns of these cells correspond to the results of IHC shown in Fig. 1. Ghrelin-ex cells can also be classified into two types: closed-type endocrine cells (arrows) and opened-type endocrine cells (arrowheads) MU, mucosa; SL, smooth muscle layer; (A, B) bar: 100 μ m

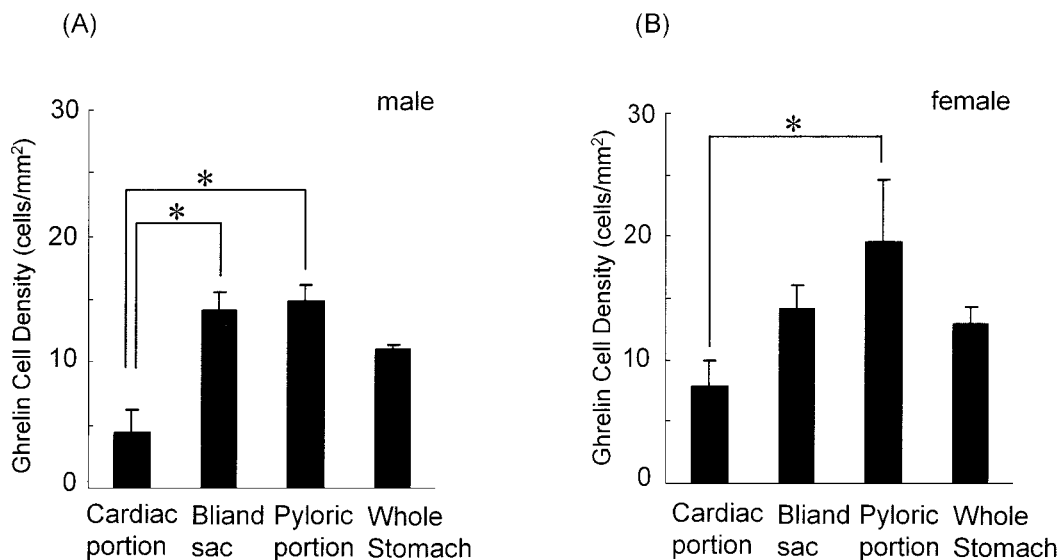

Fig. 5. Histogram showing the densities of ghrelin-ip cells (cells/mm²) in different parts of the stomach. Ghrelin cell densities in the male (A) and female (B) are shown as number of cells per square mm. The density of ghrelin-ip cells increased gradually in the direction to the pyloric portion of the stomach in both sexes. Although there were no significant differences, the mean values of ghrelin-ip cells densities in the female were greater than that in the male in the cardiac, pyloric portions and whole stomach. Three fishes were used in this study, and five independent areas were measured in each portion. Asterisk, $P < 0.05$

other parts of the gastrointestinal tract. A few ghrelin-ip cells were found in the villi of the mucosa, but most ghrelin-ip cells were observed at the bottom of the fundus. Ghrelin cells in the stomach could be classified into two types: closed-type endocrine cells which were observed in the base of the mucosal layer (Fig. 3A; arrows) and opened-type endocrine cells, whose processes extended to the gut lumen (Fig. 3B; arrowhead), and no marked differences were found between immunoreactivities of the two types of ghrelin-ip cells. Moreover, notable differences between staining patterns in male and female specimens were not found. Using the ISH method, ghrelin mRNA-expressing cells (ghrelin-ex cells) were observed throughout the stomach mucosa (Fig. 4). Ghrelin-ex cells detected by ISH showed the same localization as that of ghrelin-ex cells detected by IHC, and two cell types with the same properties as those found by IHC were also detected. Morphometric analysis revealed that ghrelin-ip cells in the stomach increased gradually in the direction toward the pyloric portion of the stomach in both sexes and that the densities of ghrelin cells in the pyloric portions were significantly higher than those in the cardiac portions (Fig. 5A, B). Although significant differences in cell density were not found, the densities of ghrelin-ip cells in female trout had a tendency to be greater than that in male trout in the cardiac and pyloric parts of the stomach. (Fig. 5A, B).

DISCUSSION

Ghrelin has been identified in several vertebrates (Hayashida *et al.*, 2001; Kaiya *et al.*, 2001; Kaiya *et al.*, 2002; Kaiya *et al.*, 2003a, b, c), and it has been found that the N-terminal regions of the ghrelins were evolutionarily highly conserved. Recently, Kaiya *et al.* (2003a) successfully isolated trout ghrelin and reported that its third serine residue was modified by either octanoic or decanoic acid. Interestingly, the first seven amino acids of the N-terminal region of trout ghrelin (GSSFLSP) and the octanoylated form are identical to those in humans, rats and chickens. N-terminal region-recognizing rabbit anti-rat ghrelin serum, which is known to react with *n*-octanoylated ghrelin but not with des-acyl ghrelin (Hosoda *et al.*, 2000), was used for IHC analysis in this study. Since the N-terminal region of trout ghrelin is identical to that of rat ghrelin, it is thought that this antiserum can specifically recognize trout ghrelin cells. Moreover, we compared the cell densities determined by IHC or ISH and found that no differences between ghrelin-ip and -ex cell densities, suggesting that almost all ghrelin-ex cells contain the mature type of ghrelin.

Although ghrelin cells exist only as closed-type cells in the rat stomach and chicken stomach (Sakata *et al.*, 2002; Wada *et al.*, 2003) we demonstrated in this study that ghrelin cells in the rainbow trout stomach include both opened- and closed-type cells. Opened-type cells are thought to be functionally regulated by receiving luminal information such as on nutrients and pH, while, closed-type cells are thought

to be regulated by some hormones, neuronal stimulation or mechanical distention (Solcia *et al.*, 1975; Lewin *et al.*, 1986). The presence of these two distinct ghrelin cell types in the stomach of rainbow trout may indicate that ghrelin secretions from these morphologically unique cell types are regulated by different mechanisms and may have distinct physiological effects compared to mammals or birds.

As reported in the rat stomach (Sakata *et al.*, 2002b), the densities of ghrelin-ip cells in the rainbow trout seemed to be higher in the female than that in the male. Ghrelin mRNA levels were also reported to be significantly higher in female than in male tilapia (Parhar *et al.*, 2003). Pagotto *et al.* (2003) reported that ghrelin levels in hypogonadal patients increased after testosterone treatment, indicating that sex hormones modulate circulating ghrelin concentrations in humans. Moreover, Matsubara *et al.* (2004) recently reported that ghrelin-ip cells express estrogen receptor α and that the number of ghrelin cells and plasma ghrelin level significantly increased three days after ovariectomy, suggesting that sex steroids regulate the expression of ghrelin. Therefore, the effect of sex steroids on ghrelin expression in the rainbow trout must be studied.

It is known that the trout stomach is composed of cardiac, blind sac and pyloric portions, and that the digestive function, tissue structure and gastric glands are different in each gastric portion (Yokote, 1982). In this study, we clearly demonstrated that the densities of ghrelin cells in these portions differed. Although the difference in cell densities in gastric portions is an interesting observation, the significance of this difference is not yet clear, and further studies to determine the significance are needed.

In summary, we have demonstrated the localization of ghrelin cells in the trout stomach and have shown that ghrelin cells exist as two types of cells, closed- and opened-type cells.

ACKNOWLEDGEMENTS

This work was partially supported by Japanese grants from Ministry of Education, Culture, Sports, Science and Technology (No. 14360104).

REFERENCES

- Adeghate E, Ponery AS (2002) Ghrelin stimulates insulin secretion from the pancreas of normal and diabetic rats. *J Neuroendocrinol* 14: 555–560
- Asakawa A, Inui A, Kaga T, Yuzuriha H, Nagata T, Fujimiya M, Katsuura G, Makino S, Fujino MA, Kasuga M (2001a) A role of ghrelin in neuroendocrine and behavioral responses to stress in mice. *Neuroendocrinology* 74: 143–147
- Asakawa A, Inui A, Kaga T, Yuzuriha H, Nagata T, Ueno N, Makino S, Fujimiya M, Nijima A, Fujino MA, Kasuga M (2001b) Ghrelin is an appetite-stimulatory signal from stomach with structural resemblance to motilin. *Gastroenterology* 120: 337–345
- Date Y, Kojima M, Hosoda H, Sawaguchi A, Mondal MS, Suganuma T, Matsukura S, Kangawa K, Nakazato M (2000) Ghrelin, a novel growth hormone-releasing acylated peptide, is synthe-

- sized in a distinct endocrine cell type in the gastrointestinal tracts of rats and humans. *Endocrinology* 141: 4255–4261
- Date Y, Nakazato M, Murakami N, Kojima M, Kangawa K, Matsukura S (2001) Ghrelin acts in the central nervous system to stimulate gastric acid secretion. *Biochem Biophys Res Commun* 280: 904–907
- Gnanapavan S, Kola B, Bustin SA, Morris DG, McGee P, Fairclough P, Bhattacharya S, Carpenter R, Grossman AB, Korbonits M (2002) The tissue distribution of the mRNA of ghrelin and subtypes of its receptor, GHS-R, in humans. *J Clin Endocrinol Metab* 87: 2988
- Hayashida T, Murakami K, Mogi K, Nishihara M, Nakazato M, Mondal MS, Horii Y, Kojima M, Kangawa K, Murakami N (2001) Ghrelin in domestic animals: distribution in stomach and its possible role. *Domest Anim Endocrinol* 21: 17–24
- Hosoda H, Kojima M, Matsuo H, Kangawa K (2000) Ghrelin and desacyl ghrelin: two major forms of rat ghrelin peptide in gastrointestinal tissue. *Biochem Biophys Res Commun* 279: 909–913
- Kaiya H, Kojima M, Hosoda H, Koda A, Yamamoto K, Kitajima Y, Matsumoto M, Minamitake Y, Kikuyama S, Kangawa K (2001) Bullfrog ghrelin is modified by *n*-octanoic acid at its third threonine residue. *J Biol Chem* 276: 40441–40448
- Kaiya H, Kojima M, Hosoda H, Moriyama S, Takahashi A, Kawauchi H, Kangawa K (2003a) Peptide purification, complementary deoxyribonucleic acid (DNA) and genomic DNA cloning, and functional characterization of ghrelin in rainbow trout. *Endocrinology* 144: 5215–5226
- Kaiya H, Kojima M, Hosoda H, Riley LG, Hirano T, Grau EG, Kangawa K (2003b) Amidated fish ghrelin: purification, cDNA cloning in the Japanese eel and its biological activity. *J Endocrinol* 176: 415–423
- Kaiya H, Kojima M, Hosoda H, Riley LG, Hirano T, Grau EG, Kangawa K (2003c) Identification of tilapia ghrelin and its effects on growth hormone and prolactin release in the tilapia, *Oreochromis mossambicus*. *Comp Biochem Physiol B Biochem Mol Biol* 135: 421–429
- Kaiya H, Van Der Geyten S, Kojima M, Hosoda H, Kitajima Y, Matsumoto M, Geelissen S, Darras VM, Kangawa K (2002) Chicken ghrelin: purification, cDNA cloning, and biological activity. *Endocrinology* 143: 3454–3463
- Kojima M, Hosoda H, Date Y, Nakazato M, Matsuo H, Kangawa K (1999) Ghrelin is a growth-hormone-releasing acylated peptide from stomach. *Nature* 402: 656–660
- Lee HM, Wang G, Englander EW, Kojima M, Greeley GH Jr (2002) Ghrelin, a new gastrointestinal endocrine peptide that stimulates insulin secretion: enteric distribution, ontogeny, influence of endocrine, and dietary manipulations. *Endocrinology* 143: 185–190
- Lewin KJ (1986) The endocrine cells of the gastrointestinal tract. The normal endocrine cells and their hyperplasias. *Pathol Annu* 21 Pt1: 1–27
- Masuda Y, Tanaka T, Inomata N, Ohnuma N, Tanaka S, Itoh Z, Hosoda H, Kojima M, Kangawa K (2000) Ghrelin stimulates gastric acid secretion and motility in rats. *Biochem Biophys Res Commun* 276: 905–908
- Matsubara M, Sakata I, Wada R, Yamazaki M, Inoue K, Sakai T (2004) Estrogen modulates ghrelin expression in the female rat stomach. *Peptides* 25: 289–297
- Nakazato M, Murakami N, Date Y, Kojima M, Matsuo H, Kangawa K, Matsukura S (2001) A role for ghrelin in the central regulation of feeding. *Nature* 409: 194–198
- Pagotto U, Gambineri A, Pelusi C, Genghini S, Cacciari M, Otto B, Castaneda T, Tschop M, Pasquali R (2003) Testosterone replacement therapy restores normal ghrelin in hypogonadal men. *J Clin Endocrinol Metab* 88: 4139–4143
- Parhar IS, Sato H, Sakuma Y (2003) Ghrelin gene in cichlid fish is modulated by sex and development. *Biochem Biophys Res Commun* 305: 169–175
- Sakata I, Nakamura K, Yamazaki M, Matsubara M, Hayashi Y, Kangawa K, Sakai T (2002a) Ghrelin-producing cells exist as two types of cells, closed- and opened-type cells, in the rat gastrointestinal tract. *Peptides* 23: 531–536
- Sakata I, Tanaka T, Matsubara M, Yamazaki M, Tani S, Hayashi Y, Kangawa K, Sakai T (2002b) Postnatal changes in ghrelin mRNA expression and in ghrelin-producing cells in the rat stomach. *J Endocrinol* 174: 463–471
- Seoane LM, Tovar S, Baldelli R, Arvat E, Ghigo E, Casanueva FF, Dieguez C (2000) Ghrelin elicits a marked stimulatory effect on GH secretion in freely-moving rats. *Eur J Endocrinol* 143: R7–R9
- Solcia E, Capella C, Vassallo G, Buffa R (1975) Endocrine cells of the gastric mucosa. *Int Rev Cyto* 42: 223–286
- Toshinai K, Mondal MS, Nakazato M, Date Y, Murakami N, Kojima M, Kangawa K, Matsukura S (2001) Upregulation of Ghrelin expression in the stomach upon fasting, insulin-induced hypoglycemia, and leptin administration. *Biochem Biophys Res Commun* 281: 1220–1225
- Tschop M, Smiley DL, Heiman ML (2000) Ghrelin induces adiposity in rodents. *Nature* 407: 908–913
- Unniappan S, Lin X, Cervini L, Rivier J, Kaiya H, Kangawa K, Peter RE (2002) Goldfish ghrelin: molecular characterization of the complementary deoxyribonucleic acid, partial gene structure and evidence for its stimulatory role in food intake. *Endocrinology* 143: 4143–4146
- Yamazaki M, Nakamura K, Kobayashi H, Matsubara M, Hayashi Y, Kangawa K, Sakai T (2002) Regulatory effect of ghrelin on growth hormone secretion from perfused rat anterior pituitary cells. *J Neuroendocrinol* 14: 156–162
- Wada R, Sakata I, Kaiya H, Nakamura K, Hayashi Y, Kangawa K, Sakai T (2003) Existence of ghrelin-immunopositive and -expressing cells in the proventriculus of the hatching and adult chicken. *Regul Pept* 111: 123–128
- Wren AM, Small CJ, Ward HL, Murphy KG, Dakin CL, Taheri S, Kennedy AR, Roberts GH, Morgan DG, Ghatei MA, Bloom SR (2000) The novel hypothalamic peptide ghrelin stimulates food intake and growth hormone secretion. *Endocrinology* 141: 4325–4328
- Yokote M (1982) VII Digestive System. In “An atlas of fish histology, normal and pathological features” Ed by T Hibiya, Kodansha LTD, pp 74–93

(Received February 19, 2004 / Accepted May 1, 2004)